Spontaneous Esophageal Stent Fracture: Original Image

Spontan Özofageal Stent Kırılması

oday, covered self-expandable metallic stent placement is an important palliative treatment method for inoperable esophageal cancer. Placement of esophageal stents is a simple, fast, and effective method

that enables swallowing in up to 90% of cases. However, life-threatening early and late complications are

observed in relation to esophageal stent placement.1-3 Major complications related to stent placement include bleeding, aspiration pneumonia, tracheal compression, perforation, and esophagorespiratory fistula. Minor complications related to stent placement include chest pain, tumoral overgrowth, stent migration, gastroesophageal reflux, stent placement failure, hiccup, foreign body sensation, stent expansion failure, tumor ingrowth, granulation tissue formation, and food bolus obstruction.1 Spontaneous stent fracture has been very rarely reported in the literature.⁴

A 79-year-old woman presented with progressive dysphagia and weight loss. An endoscopy detected a distal esophageal tumor. Histopathological examination was re-

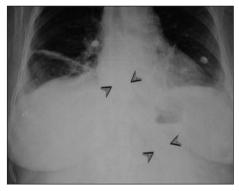

FIGURE 1: Postero-anterior chest radiograph; stent in the esophagus after first procedure.

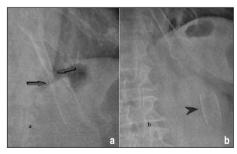

FIGURE 2: a. Radiograph, eight months after esophageal stent placement. Fracture due to compression of the stent is evident. **b.**Second stent shown on plain radiograph. Part of first stent distally broken off, falling into the stomach.

Yener AYDIN,^a Atilla EROĞLU^a

^aDepartment of Thoracic Surgery, Atatürk University Faculty of Medicine, Erzurum

Geliş Tarihi/*Received:* 19.04.2012 Kabul Tarihi/*Accepted:* 21.12.2012

Yazışma Adresi/*Correspondence:* Yener AYDIN Ataturk University Faculty of Medicine, Department of Thoracic Surgery, Erzurum, TÜRKİYE/TURKEY dryeneraydin@hotmail.com

Key Words: Esophageal neoplasms; esophagoscopes

Anahtar Kelimeler: Özofagus tümörleri; özofagoskoplar

Turkiye Klinikleri J Gastroenterohepatol 2013;20(1):37-8

Copyright © 2013 by Türkiye Klinikleri

ported as squamous cell carcinoma. Computed tomography showed liver metastasis. A covered, selfexpandable metallic 12 cm Ultraflex esophageal stent (Boston Scientific, Natick, MA, USA) was used in patient treatment; no complications due to stent placement occurred (Figure 1). Eight months later, the patient again presented with dysphagia. A posteroanterior chest X-ray revealed what appeared to be a broken distal stent with compression of the tumor (Figure 2a). Three days later, the stent was completely fractured, and a second stent was implanted (Figure 2b). The broken pieces of the stent were removed endoscopically (Figure 3).



FIGURE 3: Pieces of stent removed at esophagoscopy.

REFERENCES

- Turkyilmaz A, Eroglu A, Aydin Y, Kurt A, Bilen Y, Karaoglanoglu N. Complications of metallic stent placement in malignant esophageal stricture and their management. Surg Laparosc Endosc Percutan Tech 2010;20(1):10-5.
- Eroğlu A, Türkyılmaz A, Aydın Y. [Stent placement in esophageal diseases]. Turkiye Klinikleri J Thor Surg-Special Topics 2009; 2(2):95-9.
- 3. Koruk I. [Esophageal cancer]. Turkiye

Klinikleri J Gastroenterohepatol-Special Topics 2011;4(2):41-6.

 Chhetri SK, Selinger CP, Greer S. Fracture of an esophageal stent: a rare but significant complication. Endoscopy 2008;40(Suppl 2):E199.